## Document heading doi: 10.21276/apjhs.2017.4.3.37 Case Report

# Hemophagocytic syndrome secondary to tuberculosis- a rare case report

## N. Rastogi\*

Department of Pathology, Government Medical College, Kota, Rajasthan, India

Received: 10-08-2017 / Revised: 18-08-2017 / Accepted: 03-09-2017

#### **ABSTRACT**

Hemophagocytic syndrome, also known as hemophagocytic lymphohistiocytosis (HLH) is the manifestation of immune dysregulation. It is associated with ineffective but increased response and infiltration of active lymphocytes and histiocytes in various organs. It presents with clinical and biochemical manifestations of fever, splenomegaly, pancytopenia, hypertriglyceridemia, hyperferrritinemia. It can be primary or secondary. Primary (genetic) usually presents in childhood. Secondary is due to infection by viruses or other etiologies are also important as early detection and treatment improves the survival rate in this devastating disease. Hemophagocytosis due to tuberculosis is uncommon. Few cases have been reported in literature. The present case report is of a 20 year male, diagnosed as secondary HLH due to tuberculosis, highlighting importance of early diagnosis and treatment of this devastating disease, thus reducing the mortality.

**Keywords:** Hemophagocytic syndrome, secondary, tuberculosis, Bone marrow

### Introduction

Hemophagocytic lymphohistiocytosis /Hemophagocytic syndrome is an immune dysregulation syndrome, associated with ineffective but exaggerated immune response and infiltration of active lymphocytes and histiocytes in various organs. It was first described in 1952 by the Scottish paediatricians James Farquhar and Albert Clarieaux, who encountered 2 infants with an unrecognized complex of cytopenias, hepatosplenomegaly and unremitting fevers. Both infants died a few weeks after initial presentation. Upon autopsy, there was evidence of widespread infiltration in the lymph nodes, spleen, liver and bone marrow with lypmhocytes and benign appearing histiocytes with hemophagocytosis. They identified this syndrome as familial hemophagocyticreticulosis [1] which is now known as HLH. Its incidence is 1.2

\*Correspondence

Dr. N Rastogi

Department of Pathology, Government Medical

College, Kota, Rajasthan, India

E Mail: nupurkota123@gmail.com

cases per 1,000,000 individuals per year [2]. It is characterized by clinical and biochemical manifestations of fever, cytopenias, splenomegaly, hypofibrinogenemia and or hypertriglyceridemia, hemophagocytosis in bone marrow/ spleen/ lymph nodes, ferrrtin> 500 ug/L, soluble CD 25> 2400 U/L and low natural killer cell activity, 5 out of these 8 criteria are required for the diagnosis. It can be either primary or secondary. Primary HLH usually presents in childhood. Secondary HLH occurs due to infection with Epstein bar virus, tuberculosis, malaria, rheumatological disorders, malignancy [3-5].

e-ISSN: 2349-0659, p-ISSN: 2350-0964

Hemophagocytosis due to tuberculosis is very rare [3,4]. Very few cases have been reported mostly in immunocompromised patients. We report a case of hemophagocytic syndrome secondary to tuberculosis in immunocompetent man. Early diagnosis and treatment is a demanding need in this devastating disease.

# Case report

A 20 year old male presented with high grade fever of 2-3 months duration, ascites and cervical lymphadenopathy. Patient did not respond to treatment for fever. He was subjected to cytology OPD for FNAC of cervical lymph node. Cytosmears from

lvmph node showed predominantly caseousnecroisis and few lymphocytes. Epithelioid granuloma were not seen on cytosmears, (Fig 1). On further investigations, S. Ferritin level was raised upto 736 ug/L ( N-24-336 ug/L in males), S. LDH level -4000 IU/L (N- 105-333 IU/L) . Liver enzymes were raised, SGOT - 52 IU/L, SGPT- 72 IU/L, renal function and other biochemistry investigations were within normal range. USG abdomen showed mild splenomegaly, hepatomegaly, multiple lymph nodes measuring upto 1.5 cm. Ascitic fluid was tapped which showed raised ADA level upto 85 U/L. Chest X-Ray was unremarkable.

Further, Bone Marrow Aspiration was done which showed hypercellular marrow with normoblastic and

megaloblastic hyperplasia. Significant increase in number of macrophages was seen with significant high hemophagocytic activity (Fig2,3). Later, biopsy of cervical lymph node was done which showed epithelioid granulomas. Hemophagocytic activity was not seen in the lymph node (Fig 4). Hence, considering all the investigation parameters, a diagnosis of Hemophagocytic lymphohistiocytosis (HLH) secondary to tuberculosis was made. Patient was put on antitubercular drugs and steroids. He responded well to the treatment within 7 days.

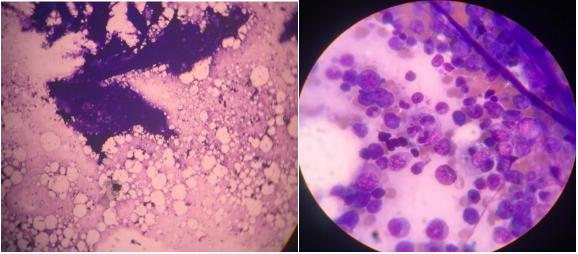

Fig 1:Cytosmears showing necrosis in cervical lymph node, MGG stain, 40 X

Fig 2:Hemopahgocytosis in bone marrow, MGG stain, 40 X

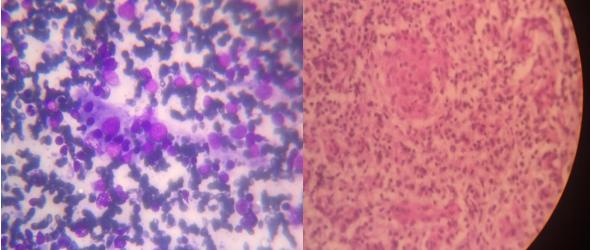

Fig 3:Hemophagocytosis in bone marrow Fig 4:Epithelioid granulomas in Lymph node MGG stain, 40 X biopsy,H&E stain, 40 X

#### Discussion

Hemophagocytic syndrome / Hemophagocytic lymphohistiocytosis (HLH) is a disorder characterized by benign proliferation of the mature histiocytes and phagocytosis of the platelet, erythrocytes, lymphocytes and their hematopoetic precursors in the Bone Marrow giving rise to cytopenias [5-8].

Many patients present with fever of unknown origin [9]. The onset of systemic manifestations is abrupt, like lymphadenopathy, pallor, fever. rash, hepatosplenomegaly, neurological manifestations, raised lactate dehydrogenase (LDH) and serum bilirubin. It may take fulminant course with fatal outcome [6,7].

Hemophagocytic syndrome is a life threatening immune dysregulatory syndrome caused by severe hypercytokinemia due to stimulated but ineffective immune process. Clinical manifestations of HLH are due to hyperactivation of CD8+ T lymphocytes and macrophages, proliferation, ectopic migration and infiltration of these cells into various organs, hypercytokinemia with persistently elevated levels of multiple proinflammatory cytokines resulting in progressive organ dysfunction that may lead to death [3].

These interrelated factors are responsible for clinical

manifestations prolonged hepatosplenomegaly, bleeding, skin rash, CNS abnormalities, jaundice and laboratory findings of bicvtopenia pancytopenia, coagulopathy, hyperlipidemia, hypofirinogenemia, hyperferritinemia, transaminitis, hyperbilirubinemia hypoalbuminemia [10].

Main causes of mortality are central nervous system dysfunction, multiorgan failure, and disseminated fungal infections bacterial due prolongedneutropenia[11-13]. HLH can be primary (familial) and secondary.

Primary HLH usually present in childhood particularly < 2 years of age [14], associated with perforin mutation. Secondary HLH is associated with production of high levels of activating cytokines by host lymphocytes and monocytes. It occurs due to infection (Epstein bar virus, parvovirus, varicella zoster, HIV, mycobacterial, fungal, leishmaniasis, leptospirosis, rickettsia, toxoplasmosis, malaria, etc), auto-immune or auto-inflammatory diseases, systemic lupus erythematosus, rheumatoid arthritis, Sjogren's Systemic Juvenile idiopathic arthritis. malignancies or iatrogenic immunosuppression [4].

To diagnose HLH 5 out of 8 of the criteria set up by Histiocytic Society 2004 must be present[15], table 1.

Table 1: Diagnostic criteria for hemophagocytic lymphohistiocytosis. According to the HLH 2004 Protocol

A diagnosis of HLH can be made if either criteria 1 or 2 is met:

- Molecular diagnosis consistent with HLH
- Clinical and laboratory criteria (at least 5/8 criteria should be fulfilled)
- Fever
- **Splenomegaly**
- Cytopenia> 2-3 cell lines in peripheral blood
- (hemoglobin < 9 g/100 ml, platelets  $< 100 \times 10$  /L, Neutrophils  $< 1.0 \times 10$  /L
- Hypertriglyceridemia and/or hypofibrinogenemia (fasting triglycerides > 3.0 mmol/L, fibrinogen < 1.5 g/L)
- Hemophagocytosis in bone marrow, spleen, CSF, or lymph nodes. No sign of malignancy
- Decreased or absent NK-cell activity (according to local laboratory reference)
- Ferritin > 500 ug/L
- sCD25 (soluble IL-2 receptor) > 2,400 U/ml

**Supportive evidence includes:** 

Cerebral symptoms with moderate pleocytosis and/or

**Elevated protein** 

**Elevated transaminases** 

**Elevated bilirubin** 

**Elevated LDH** 

Our patient fulfilled 5 out of 8 criteria as he had fever, splenomegaly, pancytopenia, bone marrow evidence of hemophagocytosis, hyperferritinemia. Bone marrow HLH. Most studies require a number of macrophage showing signs of phagocytic activity above 2-3 % and a median of 6 histiocytes per 500 nucleated cells [17]. Hemophagocytosis due to tuberculosis is unusual.

aspiration has a sensitivity of 84 % for the diagnosis of

Rastogi

There are only few cases reported. HLH due to tuberculosis has high mortality rate (50%). Most of case report reveals death of the patient [16]. Judicious case detection and timely management have important prognostic significance. Poor prognostic markers are age over 30 years, high ferritin, delay in treatment, disseminated intravascular coagulation, etc.

#### Conclusion

Tuberculosis, is a common disease in India, with varied manifestations. It can also present as HLH. Prompt diagnosis and early initiation of treatment can reduce the high mortality associated with this disease.

### Acknowledgements

Patient and his relatives

#### References

- Farquher JW, Claireaux AE. Familial hemophagocytic reticulosis. Arch dis Child, 1952; 27: 519- 525
- 2. Henter JI, Elinder G, Soder O, et al. Incidence in Sweden and clinical features of familial hemophagocyticlymphohistiocytosis. ActaPaediatr Scand. 1991;80:428-435
- 3. ArijitSinha, Adreesh Mukherjee. A case of hemophagocytic syndrome due to tuberculosis: uncommon manifestation of a common disease. Case reports in medicine. 2014:613845.
- 4. ArindamKar gupta, Indrani Das.Disseminated tuberculosis presenting as hemophagoctyic lymphohsitiocytosis. Asian Journal of pharmaceutical and clinical research, 2016;9(3):12
- **5.** Anupama P Gupta, SN Parate. Hemophagocytic syndrome: A cause for fatal outcome in tuberculosis, Indian Journal of Pathology and Microbiology. 2009;52(2): 260-262
- **6.** Brunning RD. Bone marrow. In: Rosai and Akerman's surgical pathology. 9<sup>th</sup> edition. St.

- Louis, Missouri, USA: MOSBY Elsevier Inc; 2005. P. 2097-8
- **7.** Fisman DN, Hemophagocytic syndrome and infection. Emerg Infect Dis 2000; 6:601-8.
- **8.** Chan JK, Ng CS, Law Ck, Ng WF, Wong KF. Reactive hemophagocytic syndrome: A study of seven fatal cases. Pathology 1987; 19: 43-50
- Palazzi DL, Kenneth L, McClain KL, Kaplan SL. Hemophagocytic Syndrome in children. An important diagnostic consideration in fever of unknown origin. Clin Infect Dis 2003; 36:306-12
- **10.** S. Weitzman, "Approach to hemophagocytic syndrome," Hematology / The Education Program of the American Society of Hematology, 2011:178-183.
- **11.** Filiponch AH. The expanding spectrum of hemophagocytic lymphohistiocytosis.CurrOpin Allergy. Clin Immunol 2011:11(6):512-16
- **12.** Bode SF, Lehmberg K, Maul-Pavicic A, Vractz T, Janka G, Stadt UZ, et al. Recent advances in the diagnosis and treatment of hemophagoctyic lymphohistiocytosis. Arthritis Res Ther 2012; 14(3):213.
- **13.** Janka GE, Familial and acquired hemophagocytic lymphohistiocytosis. Annu Rev Med 2012; 63:233-46
- **14.** K.G. Ericson, B. Fadeel, S. Nilsson- Ardnor et al, "Spectrum of perforin gene mutation in familial hemophagocyticlymphohistiocytosis," The American Journal of Human Genetics, 2001; 68(3):590-597
- **15.** J.I. Henter, A. Horne, M. Arico et al., "HLH diagnostic and therapeutic guidelines for hemophagocytic lymphohistiotosis," Pediatric Blood and Cancer, 2004; 48(2):124-131
- **16.** Y.E. Claessens, F. Pene, M. Tulliez, A. Cariou, and J.D. Chiche, "Life threatening hemophagocytic syndrome related to mycobacterium tuberculosis," European Journal of Emergency Medicine, 2006; 13(3): 172-17
- **17.** N. Zemed, S. Khatib, et al Secondary hemophagocytic lymphohisitocyotis related to hematopoetic tuberculosis, Egyptian Journal of Chest Diseases and Tuberculosis, 2016; 65(1):365-367.

Source of Support: Nil Conflict of Interest: Nil